Hip Impingement: Identifying and Treating a Common Cause of Hip Pain

GEOFFREY S. KUHLMAN, MD, Hinsdale Family Medicine Residency, Hinsdale, Illinois BENJAMIN G. DOMB, MD, Hinsdale, Illinois

Femoroacetabular impingement, also known as hip impingement, is the abutment of the acetabular rim and the proximal femur. Hip impingement is increasingly recognized as a common etiology of hip pain in athletes, adolescents, and adults. It injures the labrum and articular cartilage, and can lead to osteoarthritis of the hip if left untreated. Patients with hip impingement often report anterolateral hip pain. Common aggravating activities include prolonged sitting, leaning forward, getting in or out of a car, and pivoting in sports. The use of flexion, adduction, and internal rotation of the supine hip typically reproduces the pain. Radiography, magnetic resonance arthrography, and injection of local anesthetic into the hip joint confirm the diagnosis. Pain may improve with physical therapy. Treatment often requires arthroscopy, which typically allows patients to resume premorbid physical activities. An important goal of arthroscopy is preservation of the hip joint. Whether arthroscopic treatment prevents or delays osteoarthritis of the hip is unknown. (*Am Fam Physician*. 2009;80(12):1429-1434, 1439-1440. Copyright © 2009 American Academy of Family Physicians.)

▶ Patient information: A handout on hip impingement, written by the authors of this article, is provided on page 1439. he hip is a ball-and-socket joint in which the articular surfaces of the femoral head and the acetabulum are lined with articular cartilage (*Figure 1*). The hip has a large range of motion in all planes, and is stabilized by a capsule, the surrounding muscles, and the labrum, which is a wedge-shaped cartilage structure that deepens the acetabulum and cushions the joint.¹

The differential diagnosis of hip pain is broad and includes conditions of the hip, lower back, and pelvis (*Table 1*). In recent years, notable progress has been made in the diagnosis and treatment of nonarthritic hip injuries. Labral tears and early cartilage damage are now recognized as common sources of pain.² Femoroacetabular impingement (FAI) is recognized as a common etiology of hip injury.³ Many joint-preserving operations, such as labral debridement, labral repair, and decompression of impinging bone lesions, are performed arthroscopically and have shown improvements in pain and function.⁴

Femoroacetabular Impingement

FAI is the abutment between the proximal femur and the rim of the acetabulum. It most often occurs anteriorly with flexion or rotation of the hip. FAI can begin in adolescence or adulthood. It usually progresses gradually and can injure the labrum and the articular cartilage of the hip, potentially limiting patients' ability to exercise and causing pain with daily activities.⁵ FAI is a common cause of labral injury, and FAI with or without labral injury has been identified as an early cause of hip osteoarthritis.^{3,5,6}

Some persons are predisposed to impingement by bony abnormalities, which can be congenital or developmental. Excessive overhang of the anterior acetabulum causes

The rights holder did not grant the American Academy of Family Physicians the right to sublicense this material to a third party. For the missing item, see the original print version of this publication.

Figure 1. Normal hip joint anatomy.

Downloaded from the American Family Physician Web site at www.aafp.org/afp. Copyright ©2009 American Academy of Family Physicians. For the private, noncommercial use of one individual user of the Web site. All other rights reserved. Contact copyrights@aafp.org for copyright questions and/or permission requests.

Clinical recommendation	Evidence rating	References
The FADIR test is the most sensitive physical examination test for FAI.	С	9
Patients suspected of having FAI should have anteroposterior radiography of the pelvis and a modified Dunn view of the hip instead of standard hip radiography to assess for bony sources of impingement.	С	11
Patients whose history and examination are consistent with FAI should undergo magnetic resonance arthrography to evaluate for labrum and articular cartilage injury, and diagnostic injection of local anesthetic to confirm that the source of pain is intra-articular.	С	13-16
Patients with FAI pain refractory to conservative measures should be referred to an orthopedic surgeon for consideration of hip arthroscopy.	С	1, 3, 17-19

FADIR = flexion, adduction, and internal rotation; FAI = femoroacetabular impingement.

A = consistent, good-quality patient-oriented evidence; B = inconsistent or limited-quality patient-oriented evidence; C = consensus, diseaseoriented evidence, usual practice, expert opinion, or case series. For information about the SORT evidence rating system, go to http://www.aafp. org/afpsort.xml.

Condition	History	Signs	Tests	Management	
Avascular necrosis of the femoral head	Pain with insidious onset that is worse with weight bearing; recent trauma or corticosteroid use	Pain with all hip motions, antalgic gait	Radiography, MRI	Surgery or close observation by an orthopedic surgeon	
Bursitis	Hip pain with exercise or direct pressure	Tender bursa over greater trochanter or iliopsoas tendon; may accompany intra-articular hip pathology	Usually none; MRI or ultrasonography can confirm	Physical therapy, corticosteroid injection; arthroscopic debridement if refractory	
Cancer	Fever, night sweats, night pain, weight loss, history of cancer	Soft tissue mass near hip (e.g., sarcoma), pelvic mass, lumbar radiculopathy (if lumbar tumor)	Radiography, CT (hip, pelvis, or lumbar spine, depending on suspected location)	Radiation, chemotherapy, surgery	
Hernia (inguinal, femoral)	Groin pain	Hernia palpated in inguinal or femoral canal	None	Surgery	
Infectious arthritis of the hip	Severe pain with recent onset, difficulty moving the hip, recent surgery, intravenous drug use	Pain with hip motion, guarding	Radiography, complete blood count, erythrocyte sedimentation rate, joint aspiration	Joint aspiration and irrigation, antibiotics	
Intra-articular loose bodies	Hip pain with exercise; recent trauma or overuse	Hip pain with log roll or Patrick (FABER) test	Radiography, magnetic resonance arthrography	Arthroscopy	
Lumbar spine pathol- ogy (e.g., T12-L2 disk herniation, degenerative disease)	Pain with walking or prolonged sitting; possible numbness, tingling, or weakness in lower extremities	Limited lumbar motion; normal hip examination; sensory or motor abnormalities in lower extremities; positive straight leg raise (possibly)	Radiography, MRI	Physical therapy, analgesics, surgery	
Muscle strain	Pain early in exercise, recent increase in exercise	Tender muscle, pain with stretching and with resistance of the affected muscle	None	lce, rest, physical therapy	
Osteoarthritis	Pain radiating to the groin, stiffness, age older than 40 years	Pain with hip rotation or Patrick (FABER) test, limited range of motion late in disease process	Radiography	Physical therapy, analgesics, surgical hip replacement or resurfacing if refractory	
Pelvic pathology (e.g., endometriosis, ovarian mass, colon cancer)	Pain unrelated to position or activity	Tenderness or mass on pelvic examination	Ultrasonography, CT, endoscopy, or laparoscopy as indicated	Treat the cause	

Table 1. Selected Differential Diagnosis of Hip Pain

CT = computed tomography; FABER = flexion, abduction, and external rotation; MRI = magnetic resonance imaging.

Hip Impingement

pincer impingement, which generally occurs during flexion or internal rotation (*Figure 2*). Exostosis or bony overgrowth of the femoral head and neck causes cam impingement.⁷ Although most persons with FAI have such bony abnormalities, some patients with normal radiography findings may have FAI and a labral tear.⁸

History

Patients with FAI typically have anterolateral hip pain. They often cup the anterolateral hip with the thumb and forefinger in the shape of a "C," termed the C-sign⁹ (*Figure 3*). Pain is sharp when turning or pivoting, especially toward the affected side. It can worsen with prolonged sitting, rising from a seat, getting into or out of a car, or leaning forward. Pain is usually gradual and progressive.

Physical Examination

Physical examination of the hip begins with inspection, then palpation and assessment of range of motion. These steps and specific maneuvers for the hip are detailed in *Table 2.*^{9,10} The flexion, adduction, and internal rotation (FADIR) test is the most sensitive physical examination test for FAI⁹ (*Figure 4*). Because some of the maneuvers can cause minor discomfort in persons without hip joint pathology, testing the uninvolved side for comparison is prudent.

Diagnostic Testing

Radiography should be performed in patients in whom the history and physical examination are consistent with FAI. An anteroposterior (AP) view of the pelvis evaluates the hips for osteoarthritis; the acetabulum for dysplasia, overhang, or retroversion; the femoral head for osteonecrosis or remodeling; the sacroiliac joints for arthritis; and the lower lumbar spine. Because standard AP and lateral views of the hip can miss important abnormalities in patients with FAI, modified Dunn view radiography, in which the hip is flexed 90 degrees and abducted 20 degrees (Figure 5), should be ordered.¹¹ This view is highly sensitive for detecting cam lesions and osteophytes on the anterior femoral neck.11

The rights holder did not grant the American Academy of Family Physicians the right to sublicense this material to a third party. For the missing item, see the original print version of this publication.



Figure 2. Hip impingement, cam and pincer mechanisms. A pincer mechanism results from excessive overhang of the acetabulum, which causes the labrum to be impinged between the acetabulum and femoral head upon hip flexion. A cam mechanism occurs when exostosis along the femoral head and neck impinges the labrum against the acetabulum.

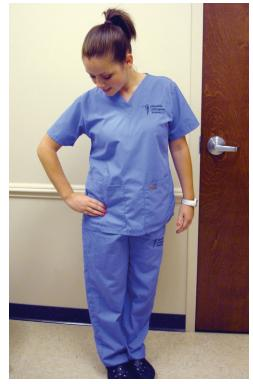

Figure 3. C-sign. Patients with femoroacetabular impingement often point to the area of pain by cupping the thumb and index finger in the shape of the letter C.

If concern for FAI persists, magnetic resonance arthrography is recommended to evaluate the labrum. Magnetic resonance imaging without arthrography has limited sensitivity (25 to 30 percent) for labral tears;

Examination component	Findings and interpretation			
Inspection of hips	Asymmetry suggests SI joint dysfunction or leg-length discrepancy either of which can cause SI joint pain, pubic symphysis pain, or muscle strain			
Palpation of bone landmarks and muscles	Tenderness indicates that tissue is involved. Tenderness over the greater trochanter suggests trochanteric bursitis, which can coincide with intra-articular hip disorder; mass suggests tumor			
Range of motion (flexion, extension,	Assess for pain; localize pain			
abduction, adduction, internal and external rotation)	Pain in a stretched muscle indicates strain; pain in groin suggests intra-articular hip disorder; pain with slight motion is concernir			
Passive (examiner moves the hip)	for septic arthritis			
Active (patient moves) Resisted (examiner resists motion	Limitation of motion reflects severity of condition; pain helps to localize source of pain			
to test muscle strength)	Weakness or pain in muscle suggests strain			
Patrick (FABER) test	Groin pain indicates an iliopsoas strain or an intra-articular hip disorder; SI pain indicates SI joint disorder; posterior hip pain suggests posterior hip impingement			
FADIR test	Reproducing the patient's anterolateral hip pain is consistent with FA			
Log roll (examiner rolls the supine leg back and forth)	Groin pain suggests an intra-articular disorder; posterior pain suggests posterior muscle strain			
Patient hops on the involved leg	Pain can occur with strain, FAI, or other intra-articular disorder, bu is concerning for hip stress fracture			
Examination of lower back, abdomen, and pelvis	Certain conditions can refer pain to the hip; check for fever or tachycardia, which suggest septic arthritis			

Information from references 9 and 10.

arthrography improves sensitivity to 90 to 92 percent.^{12,13} Arthrography is usually accompanied by a diagnostic injection of local anesthetic (e.g., 10 mL of bupivacaine [Marcaine]).

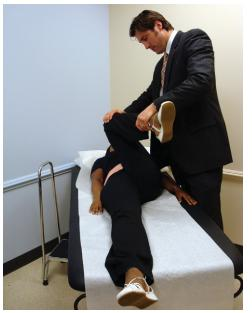

Figure 4. Flexion, adduction, and internal rotation (FADIR) test.

The patient should keep a pain diary for four days after the injection; relief of pain confirms an intra-articular origin of pain. The physician should keep in mind, however, that labral tears can be asymptomatic.

One retrospective study found that intraarticular injection of the hip with bupivacaine during magnetic resonance arthrography has 92 percent sensitivity, 97 percent specificity, and 90 percent accuracy for diagnosis of an intra-articular disorder.¹⁴ The absence of pain relief with the injection suggests an extraarticular source of pain, which theoretically rules out FAI.¹⁵ However, the anesthetic will not relieve pain in some patients because contrast media can irritate the joint. In these patients, a separate diagnostic injection with bupivacaine can be done.

Management

There are no published studies of nonsurgical treatment of FAI. Because FAI is typically symptomatic with activities of daily living, recommending rest from exercise is not likely to be beneficial. Analgesics have a limited role, and a trial of physical therapy is

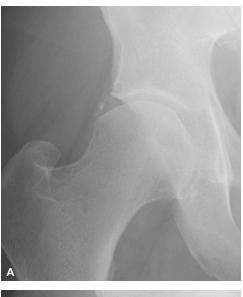

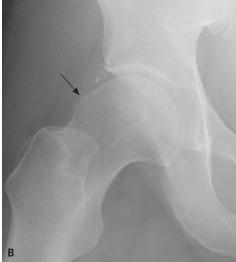

2

Figure 5. Hip radiographs of a 50-year-old man with hip impingement. (*A*) The anteroposterior view is essentially normal. (*B*) The Dunn view shows a cam lesion on the superior aspect of the femoral neck (*arrow*). (*C*) Dunn view radiograph taken after arthroscopic osteoplasty of the cam lesion (*arrow*).

prudent. Treatment goals are to improve hip muscle flexibility and strength, posture, and other muscle or joint deficits identified in the physical examination. Patients with refractory cases should be referred to an orthopedic subspecialist for consideration of arthroscopy.

The goals of arthroscopy are to alleviate impingement, to repair or remove injured tissue, and to prevent or delay osteoarthritis. To alleviate impingement, pincer and cam lesions are removed and femoral offset is corrected, restoring bony alignment (*Figure 6*). Injured labral tissue is repaired or debrided. Studies of arthroscopic management of FAI are limited to case series.

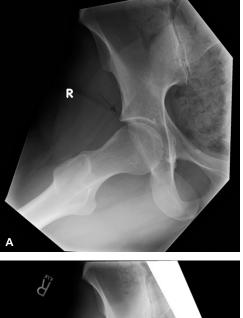

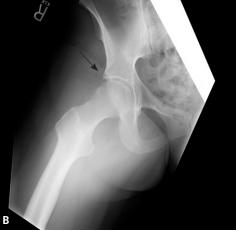

Figure 6. Pincer lesion. (*A*) Modified Dunn view of a hip with a pincer lesion (*arrow*). (*B*) Postoperative radiograph shows that the pincer lesion (*arrow*) is reduced.

One study of 45 professional athletes undergoing arthroscopy for FAI showed that 42 (93 percent) returned to professional sports.¹⁶ A study of 100 patients with FAI yielded good or excellent results in 75 percent of patients at one year.¹⁷ Another study of 19 patients showed that 16 (84 percent) improved.¹⁸

Predictors of favorable outcomes from arthroscopy include mechanical symptoms (e.g., locking, catching, popping) and sharp pain. The presence of osteoarthritis reduces the likelihood of a positive result.^{16,19}

Risks of surgery include neurovascular injury, infection, deep venous thrombosis, and heterotopic bone formation. Theoretic risks unique to arthroscopic treatment of FAI are femoral neck fracture and avascular necrosis of the femoral head, but few cases have been reported. It is hypothesized that arthroscopic treatment of FAI can prevent or delay the onset or progression of osteoarthritis of the hip, but this has yet to be demonstrated with long-term clinical follow-up.

The Authors

GEOFFREY S. KUHLMAN, MD, FAAFP, is a primary care sports medicine physician in private practice, and coordinates sports medicine and orthopedic curricula for the Hinsdale (III.) Family Medicine Residency. He holds a certificate of added qualification in sports medicine.

BENJAMIN G. DOMB, MD, is an orthopedic surgeon in private practice in Hinsdale, Ill.

Address correspondence to Geoffrey S. Kuhlman, MD, FAAFP, Hinsdale Family Medicine Residency, 135 N. Oak St., Hinsdale, IL 60521 (e-mail: gkuhlman@pol.net). Reprints are not available from the authors.

Author disclosure: Nothing to disclose.

REFERENCES

- 1. Seldes RM, Tan V, Hunt J, Katz M, Winiarsky R, Fitzgerald RH Jr. Anatomy, histologic features, and vascularity of the adult acetabular labrum. *Clin Orthop Relat Res.* 2001;(382):232-240.
- Byrd JW. Hip morphology and related pathology. In: Johnson D, Pedowitz RA, eds. *Practical Orthopaedic Sports Medicine and Arthroscopy*. Philadelphia, Pa.: Lippincott Williams & Wilkins; 2007:491-503.
- Ganz R, Parvizi J, Beck M, Leunig M, Nötzli H, Siebenrock KA. Femoroacetabular impingement: a cause for osteoarthritis of the hip. *Clin Orthop Relat Res.* 2003;(417):112-120.

- Byrd JW, Jones KS. Prospective analysis of hip arthroscopy with 2-year follow-up. *Arthroscopy*. 2000;16(6): 578-587.
- Beck M, Kalhor M, Leunig M, Ganz R. Hip morphology influences the pattern of damage to the acetabular cartilage: femoroacetabular impingement as a cause of early osteoarthritis of the hip. J Bone Joint Surg Br. 2005;87(7):1012-1018.
- McCarthy JC, Noble PC, Schuck MR, Wright J, Lee J. The Otto E. Aufranc Award: The role of labral lesions to development of early degenerative hip disease. *Clin Orthop Relat Res.* 2001;(393):25-37.
- Ito K, Minka MA II, Leunig M, Werlen S, Ganz R. Femoroacetabular impingement and the cam-effect. A MRI-based quantitative anatomical study of the femoral head-neck offset. J Bone Joint Surg Br. 2001;83(2):171-176.
- Wenger DE, Kendell KR, Miner MR, Trousdale RT. Acetabular labral tears rarely occur in the absence of bony abnormalities. *Clin Orthop Relat Res.* 2004;(426):145-150.
- 9. Byrd JW. Physical examination. In: Operative Hip Arthroscopy. New York, NY: Springer; 2005:36-50.
- Martin RL, Sekiya JK. The interrater reliability of 4 clinical tests used to assess individuals with musculoskeletal hip pain. J Orthop Sports Phys Ther. 2008;38(2):71-77.
- Meyer DC, Beck M, Ellis T, Ganz R, Leunig M. Comparison of six radiographic projections to assess femoral head/neck asphericity. *Clin Orthop Relat Res.* 2006;445:181-185.
- Toomayan GA, Holman WR, Major NM, Kozlowicz SM, Vail TP. Sensitivity of MR arthrography in the evaluation of acetabular labral tears. *AJR Am J Roentgenol.* 2006;186(2):449-453.
- Czerny C, Hofmann S, Neuhold A, et al. Lesions of the acetabular labrum: accuracy of MR imaging and MR arthrography in detection and staging. *Radiology*. 1996;200(1):225-230.
- Byrd JW, Jones KS. Diagnostic accuracy of clinical assessment, magnetic resonance imaging, magnetic resonance arthrography, and intra-articular injection in hip arthroscopy patients. *Am J Sports Med.* 2004;32(7):1668-1674.
- 15. Martin RL, Irrgang JJ, Sekiya JK. The diagnostic accuracy of a clinical examination in determining intra-articular hip pain for potential hip arthroscopy candidates. *Arthroscopy*. 2008;24(9):1013-1018.
- Philippon M, Schenker M, Briggs K, Kuppersmith D. Femoroacetabular impingement in 45 professional athletes: associated pathologies and return to sport following arthroscopic decompression. *Knee Surg Sports Traumatol Arthrosc.* 2007;15(7):908-914.
- Larson CM, Giveans MR. Arthroscopic management of femoroacetabular impingement: early outcomes measures. Arthroscopy. 2008;24(5):540-546.
- Ilizaliturri VM Jr, Orozco-Rodriguez L, Acosta-Rodríguez E, Camacho-Galindo J. Arthroscopic treatment of cam-type femoroacetabular impingement: preliminary report at 2 years minimum follow-up. J Arthroplasty. 2008; 23(2):226-234.
- Stähelin L, Stähelin T, Jolles BM, Herzog RF. Arthroscopic offset restoration in femoroacetabular cam impingement: accuracy and early clinical outcome. *Arthroscopy*. 2008;24(1):51-57.